Hip Anatomy Diagram



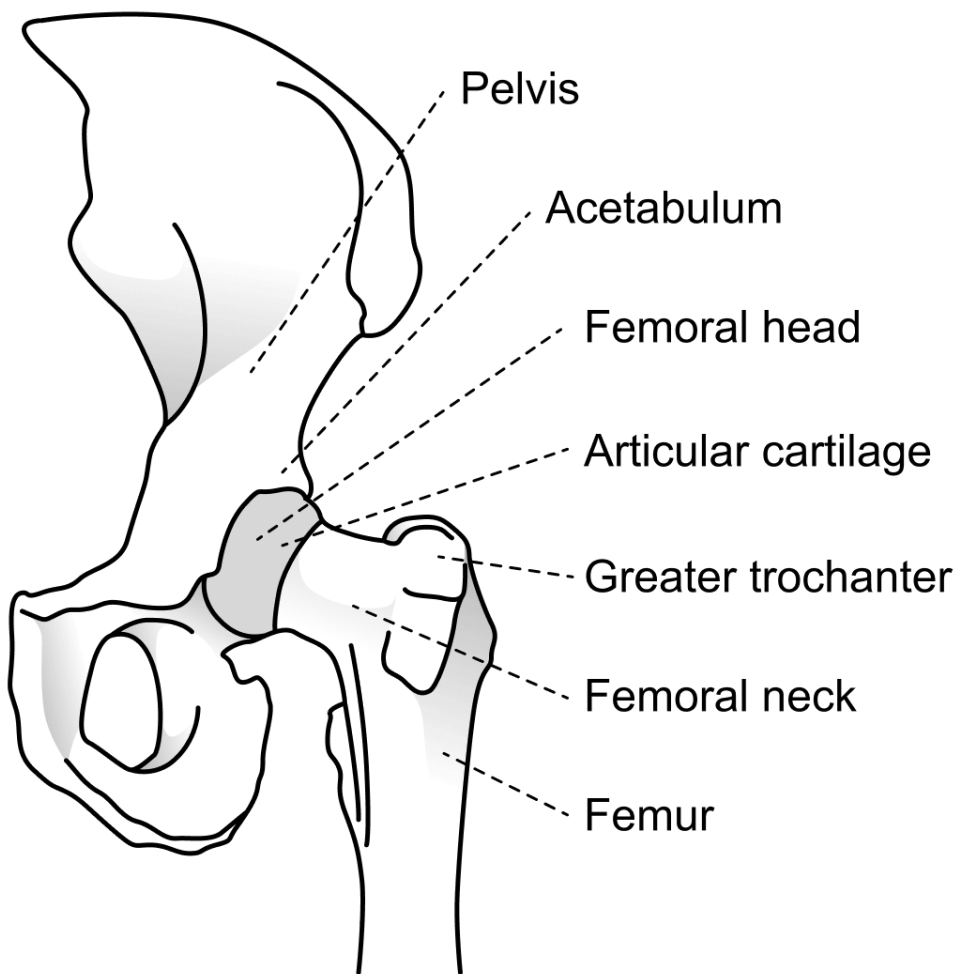

Professional, C. C. M. (n.d.). Hip joint. Cleveland Clinic.
<https://my.clevelandclinic.org/health/body/24675-hip-joint>

Key components of the hip	Hip functions
<ul style="list-style-type: none">• Pelvis: The bony structure located at the base of the spine, supporting the lower limbs.• Acetabulum: The socket in the pelvis that holds the head of the femur, forming the hip joint.• Femoral head: The rounded top part of the femur that fits into the acetabulum.• Articular cartilage: Smooth tissue that covers the ends of bones in joints, facilitating smooth movement.• Greater trochanter: The large, prominent area on the femur to which muscles attach.• Femoral neck: The narrow section of bone connecting the femoral head to the femur.• Femur: The thigh bone, which is the longest and strongest bone in the body.	<ul style="list-style-type: none">• Dynamic support: The hip joint is crucial for supporting the weight of the body and trunk, whether stationary or in motion. When functioning optimally, it ensures balance during various activities.• Force and load transmission: The hip joint plays a pivotal role in transferring forces and loads from the spine (axial skeleton) to the legs and feet (lower extremities). This is essential for effective weight-bearing and efficient movement in daily activities.• Mobility: The hip joint permits flexion and extension along the transverse axis, internal and external rotation along the longitudinal axis, and abduction and adduction along the sagittal axis.

Additional notes